Surface projections of the lobes and the fissures of the lungs



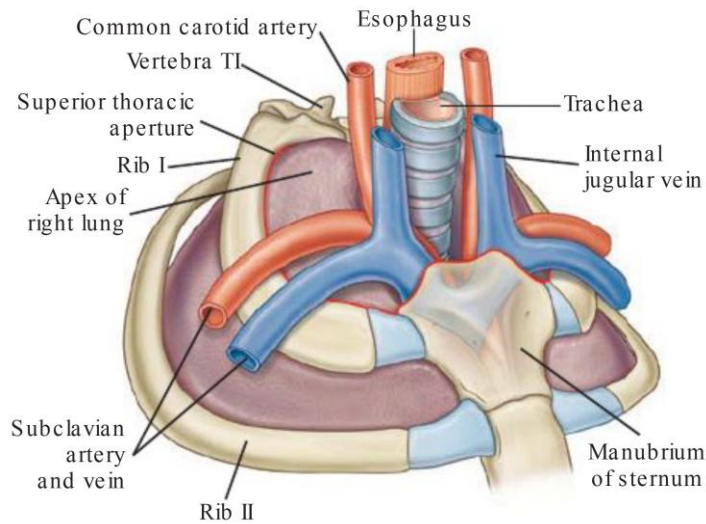

Superior thoracic aperture

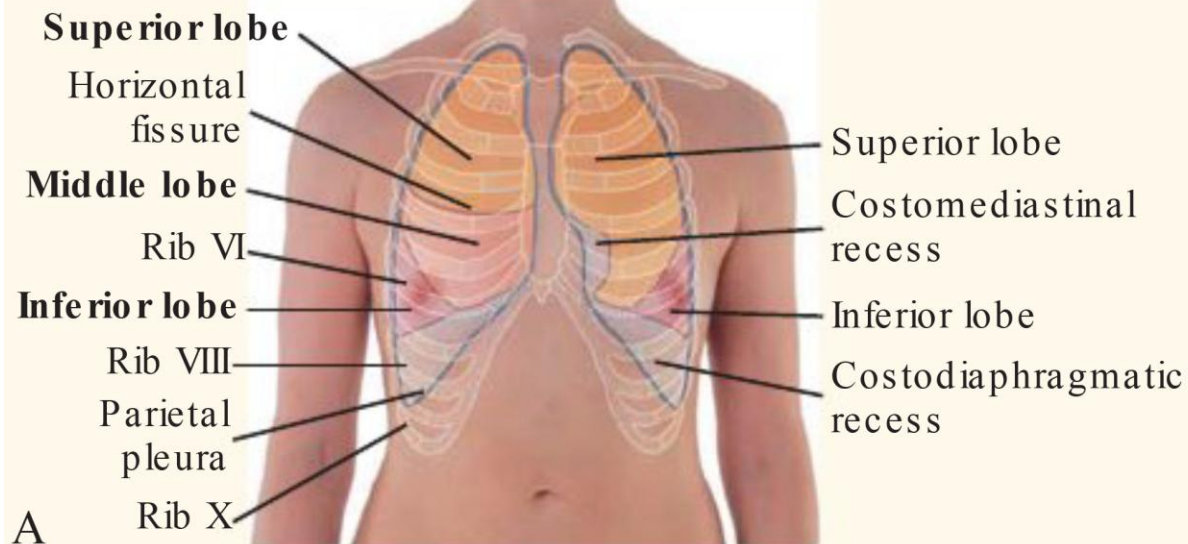

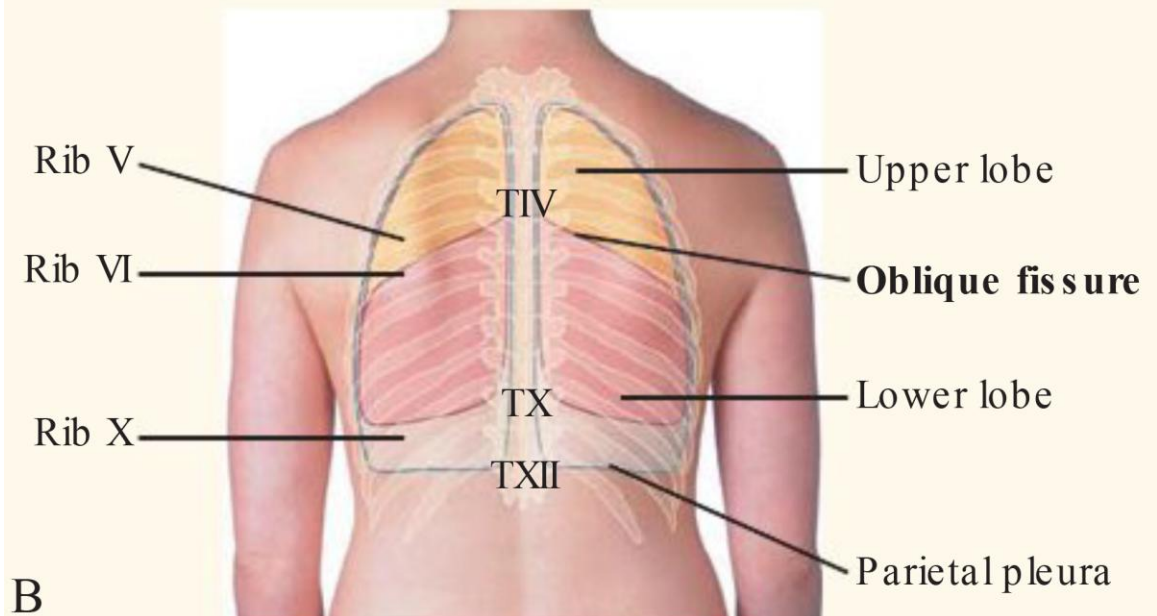

Pulmonary vessels of lungs



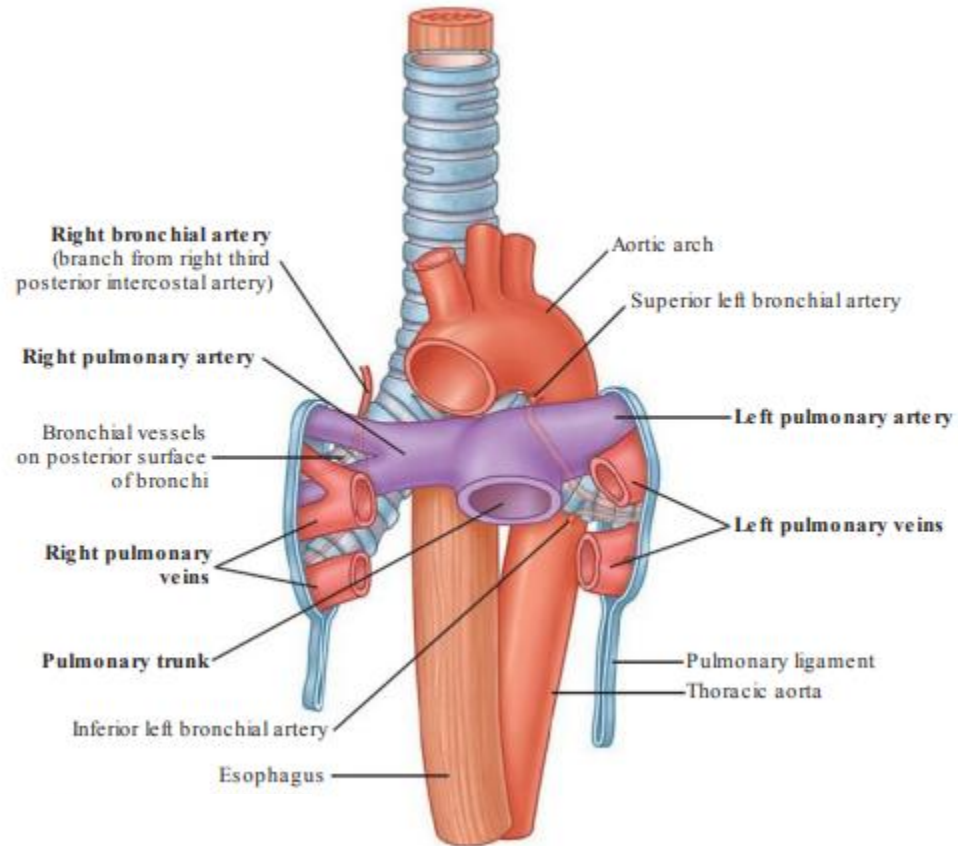

Source: Gray's Basic Anatomy

Pulmonary innervation

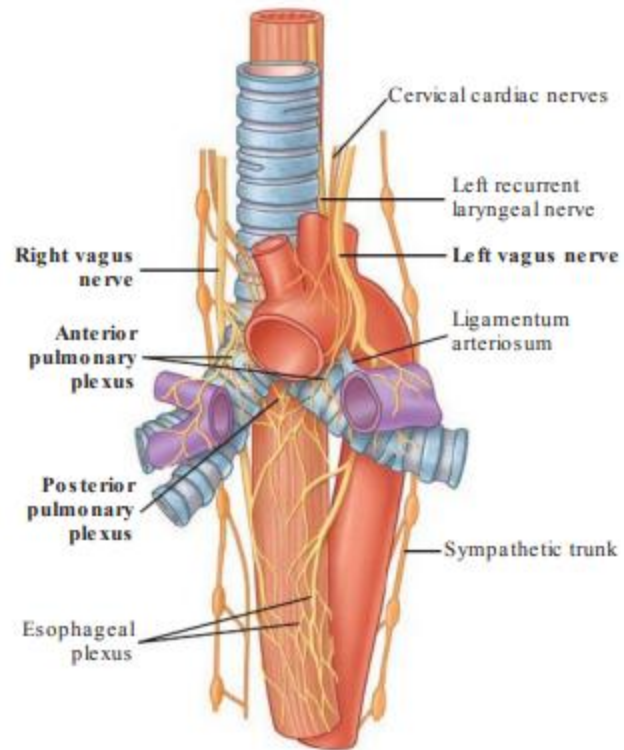

Source: Gray's Basic Anatomy

Lymphatic drainage of lungs



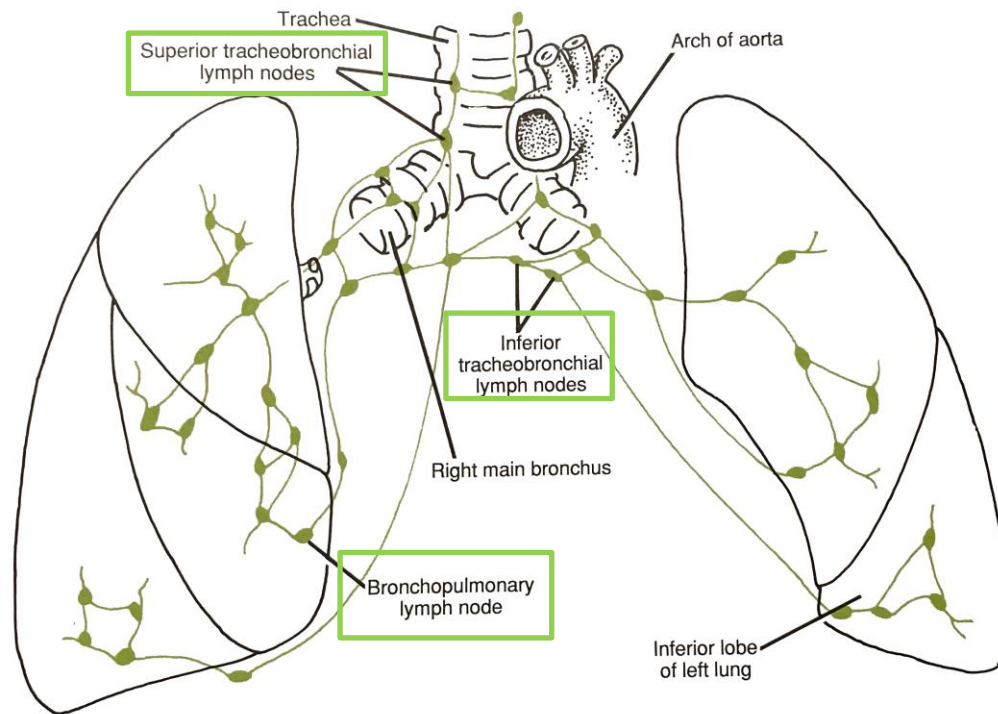

Source: Moore: Clinically oriented anatomy



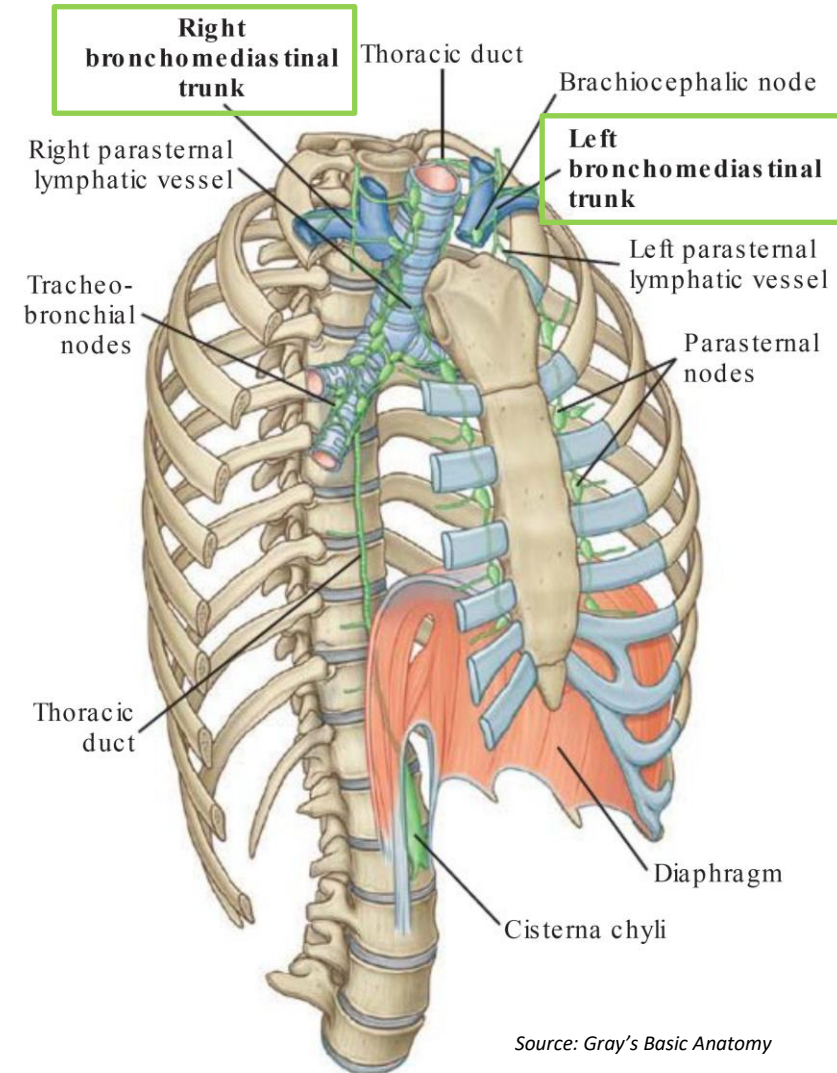

Source: Gray's Basic Anatomy